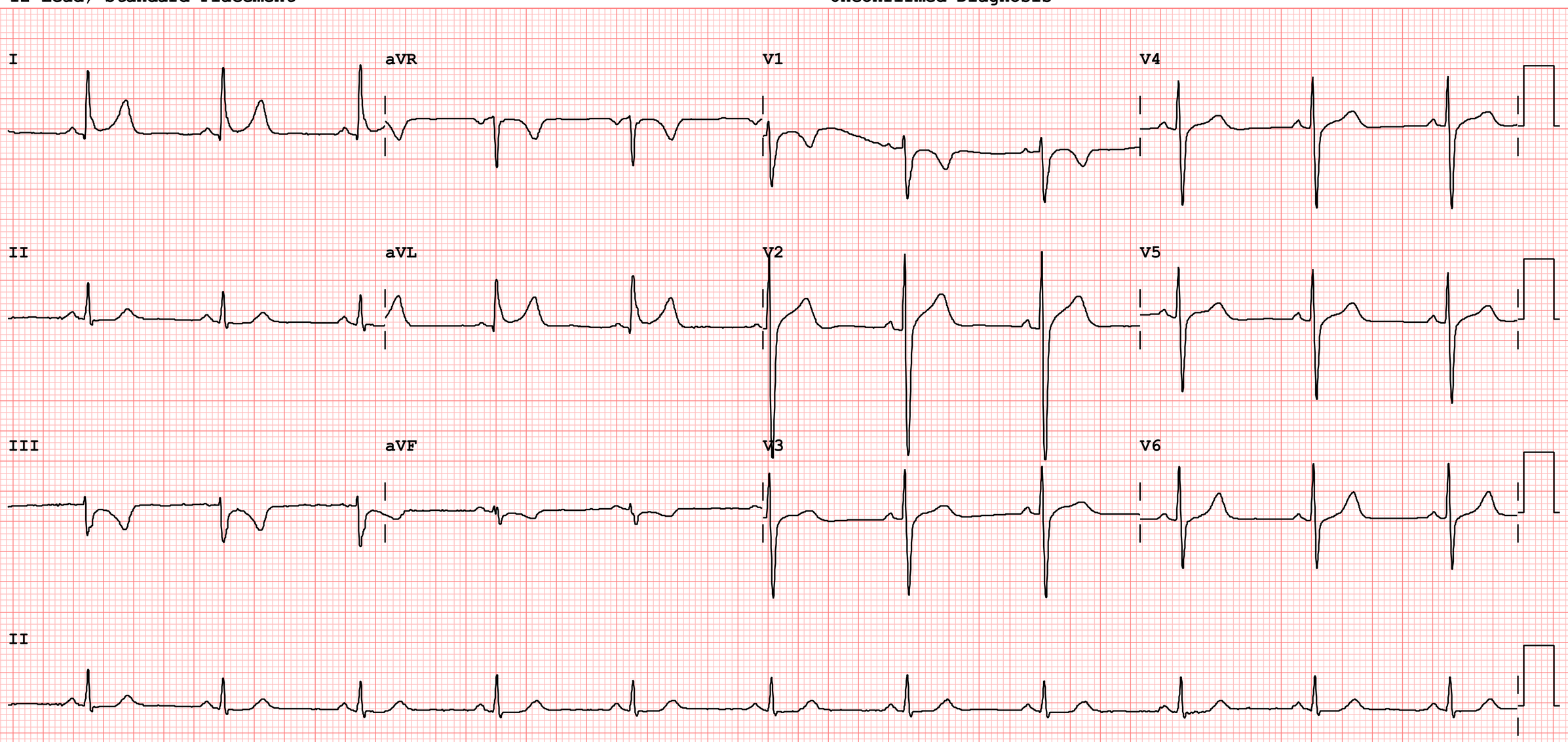
PALLEBOINA ASHOK 06/06/2021 10:48:58

52 Years Male SRINIVASA HEART CENTRE,HNK,WGL.

Rate	66	. SINUS RHYTHM.....normal P axis, V-rate 50- 99
RR	909	. BORDERLINE SHORT PR INTERVAL.....PR int <120mS
PR	118	. ABNORMAL R-WAVE PROGRESSION, LATE TRANSITION.....QRS area<0 in V5/V6
QRSD	88	. NONSPECIFIC T ABNORMALITIES, INFERIOR LEADS.....T <-0.10mV, II III aVF
QT	376	. BASELINE WANDER IN LEAD(S) V1
QTcB	394	
QTcF	388	
--AXIS--		
P	36	
QRS	-13	
T	-18	

- ABNORMAL ECG -

12 Lead; Standard Placement Unconfirmed Diagnosis



Device: Speed: 25 mm/sec Limb: 10 mm/mV Chest: 10.0 mm/mV F 60~ 0.15-150 Hz 100B CL P?